

EUROPEAN JOURNAL OF CARDIO-THORACIC SURGERY

Endocarditis of the mitral valve with left ventricular atrial fistula

David Prieto, Beatriz Ferreira and Manuel J. Antunes

Eur J Cardiothorac Surg 2009;36:1078-

DOI: 10.1016/j.ejcts.2009.06.031

This information is current as of December 23, 2009

The online version of this article, along with updated information and services, is
located on the World Wide Web at:

<http://ejcts.ctsnetjournals.org/cgi/content/full/36/6/1078>

The European Journal of Cardio-thoracic Surgery is the official Journal of the European Association for Cardio-thoracic Surgery and the European Society of Thoracic Surgeons. Copyright © 2009 by European Association for Cardio-Thoracic Surgery. Published by Elsevier. All rights reserved. Print ISSN: 1010-7940.

Images in cardio-thoracic surgery

Endocarditis of the mitral valve with left ventricular atrial fistula

David Prieto^a, Beatriz Ferreira^b, Manuel J. Antunes^{a,*}

^aCentre of Cardiothoracic Surgery, University Hospital, Coimbra, Portugal

^bMaputo Heart Institute, Maputo, Mozambique

Received 3 June 2009; accepted 22 June 2009; Available online 18 August 2009

Keywords: Endocarditis; Mitral valve; Fistula

A 13-year-old boy presented with a 2-month dyspnoea history.

The echocardiogram revealed a sacular structure of the anterior mitral leaflet bulging into left atrium. An aneurysm was identified in the posterior paracommissural position, above A3, which ruptured into the left atrium (Fig. 1). The aneurysm and fistula were successfully closed (Video).

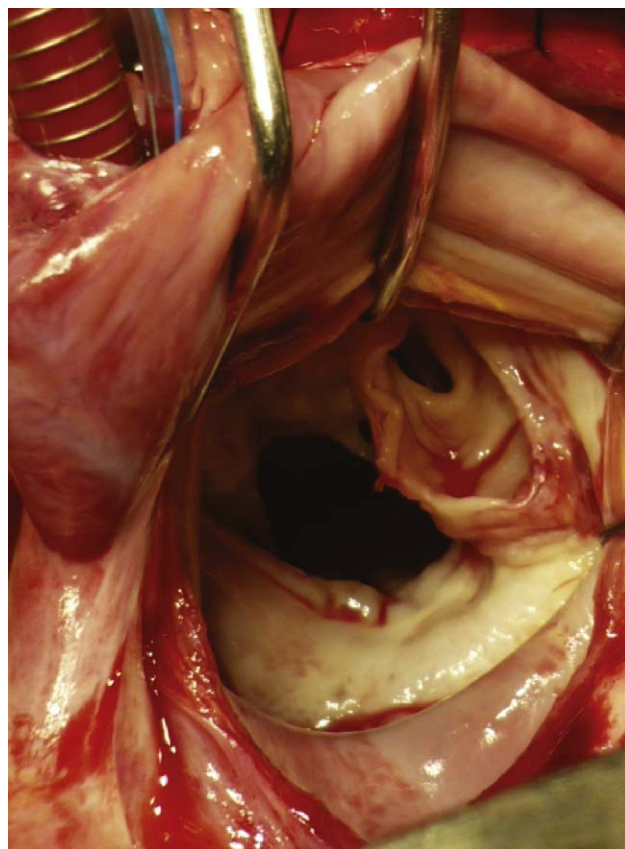

Fig. 1. Intra-operative photograph with atrial view of the aneurysm, already partially de-roofed. A fistula from the left ventricle can be seen in the floor of the aneurysm.

* Corresponding author. Address: Centro de Cirurgia Cardiorácica, Hospitais da Universidade, 3000-075 Coimbra, Portugal. Tel.: +351 239400418; fax: +351 239829674.

E-mail address: antunes.cct.huc@sapo.pt (M.J. Antunes).

Appendix A. Supplementary data

Supplementary data associated with this article can be found, in the online version, at doi:10.1016/j.ejcts.2009.06.031.

Endocarditis of the mitral valve with left ventricular atrial fistula

David Prieto, Beatriz Ferreira and Manuel J. Antunes

Eur J Cardiothorac Surg 2009;36:1078-

DOI: 10.1016/j.ejcts.2009.06.031

This information is current as of December 23, 2009

| | |
|---|---|
| Updated Information & Services | including high-resolution figures, can be found at: http://ejcts.ctsnetjournals.org/cgi/content/full/36/6/1078 |
| Supplementary Material | Supplementary material can be found at: http://ejcts.ctsnetjournals.org/cgi/content/full/36/6/1078/DC1 |
| Subspecialty Collections | This article, along with others on similar topics, appears in the following collection(s): Valve disease http://ejcts.ctsnetjournals.org/cgi/collection/valve_disease |
| Permissions & Licensing | Information about reproducing this article in parts (figures, tables) or in its entirety can be found online at: http://ejcts.ctsnetjournals.org/misc/Permissions.shtml |
| Reprints | Information about ordering reprints can be found online: http://ejcts.ctsnetjournals.org/misc/reprints.shtml |

EUROPEAN JOURNAL OF
CARDIO-THORACIC
SURGERY