

## CASE REPORT

# Long-term survival in a patient with brain metastases of papillary thyroid carcinoma

Daniela Guelho,<sup>1,2</sup> Cristina Ribeiro,<sup>1</sup> Miguel Melo,<sup>1,2</sup> Francisco Carrilho<sup>1</sup>

<sup>1</sup>Endocrinology, Diabetes and Metabolism Department, Coimbra Hospital and University Centre, Coimbra, Portugal

<sup>2</sup>Faculty of Medicine of University of Coimbra, Coimbra, Portugal

## Correspondence to

Dr Daniela Guelho, daniela\_guelho@hotmail.com

Accepted 23 February 2016

## SUMMARY

We present the case of a 43-year-old woman who underwent total thyroidectomy with bilateral lymphadenectomy for a papillary thyroid carcinoma (PTC), solid variant (T4bN1bMx), with V600E *BRAF* mutation. After ablative therapy, she presented undetectable thyroglobulin (Tg) but progressively increasing anti-Tg antibodies (TgAbs). During follow-up, nodal, lung and brain metastases were identified. She was submitted to surgical excision of lung lesions, radiosurgery of brain metastases and five radioiodine treatments. The latest brain MRI showed no lesions, pulmonary CT showed stable micronodules and there was progressive reduction in TgAbs. This is a peculiar case of a PTC with lung and brain metastatic lesions detected through TgAbs. Initial histological and molecular study suggested a more aggressive clinical behaviour, which was eventually confirmed. Although PTC brain metastases are extremely rare and present poor prognosis, our patient presented a good response to treatment and longer survival than usually reported for similar cases.

## BACKGROUND

Papillary thyroid carcinoma (PTC) is the most common thyroid carcinoma, representing almost 85% of newly diagnosed cases.<sup>1</sup> PTC has a relatively benign course, with a 10-year survival rate of 90–95%.<sup>2</sup> In adults, the frequency of nodal metastasis may approach 90%, and is minuscule in half the cases, without repercussion on patient prognosis.<sup>3–4</sup> Only 10–15% of patients with differentiated thyroid carcinoma develop distant metastasis, with lungs and bones as the most frequently involved organs.<sup>5–6</sup> Brain metastasis occurs only in 0.1–5% of cases.<sup>7</sup> These lesions can be either totally silent or very symptomatic and life-threatening. When present, they can cause a significant reduction in survival. The median overall survival reported in a previous series after brain metastasis diagnosis is 9.4 months.<sup>8–18</sup>

We report a peculiar case of a young woman with PTC. This patient not only had positive thyroglobulin autoantibodies (TgAbs), used as a marker of clinical evolution, but also developed brain metastasis. After being submitted to an aggressive multimodal treatment approach, she presented a significantly longer survival than that usually described for similar situations.

## CASE PRESENTATION

We report a case of a 43-year-old woman with a history of PTC (pT4N1bMx) submitted to total

thyroidectomy with bilateral lymphadenectomy followed by radioactive iodine (RAI) remnant ablating after levothyroxine withdrawal (April 2000). The histological study confirmed a PTC, solid variant, devoid of capsule and with extra-thyroid tissue invasion; massive metastases were found in 9 left and 13 right cervical lymph nodes. The molecular study of the tumour revealed the presence of the V600E *BRAF* mutation with neither telomerase reverse transcriptase (TERT) nor NRAS alterations.

The patient received 170mCi of RAI (<sup>131</sup>I) for ablation; a post-therapy whole body scan (WBS) showed strong cervical uptake compatible with thyroid remnants, together with a lesion on the suprasternal notch area and diffuse bilateral pulmonary uptake. Subsequently, the patient was maintained under suppressive therapy with levothyroxine.

After initial treatment, her thyroglobulin (Tg) levels progressively reduced to values <1 ng/mL after 14 months, but her TgAbs never decreased below the positive cut-off level, and after an initial fluctuation period, gradually increased over time, reaching values of 4349 UI/mL (figure 1). At this time, neck ultrasound revealed no significant alterations, but RAI WBS showed suprasternal, laterocervical and pulmonary uptake. Chest and abdomen CT scans revealed bilateral multiple small pulmonary lesions <8 mm in size. The patient received two other RAI treatments (December 2000 and July 2001, respectively), following levothyroxine withdrawal, with a total dose of 147mCi and 162mCi of <sup>131</sup>I, respectively. Over the next 8 years, she presented good general performance and continual echographic surveillance revealed no new lesions. Analytical follow-up showed stable TgAbs (between 2000 and 3000 UI/mL), with undetectable Tg levels (figure 1).

Later, there was an exponential increase of TgAbs, which reached values of 17 781 UI/mL in February 2009 (figure 1), and she was submitted to a fourth course of RAI therapy with 135mCi of



**To cite:** Guelho D, Ribeiro C, Melo M, et al. *BMJ Case Rep* Published online: [please include Day Month Year] doi:10.1136/bcr-2015-213824

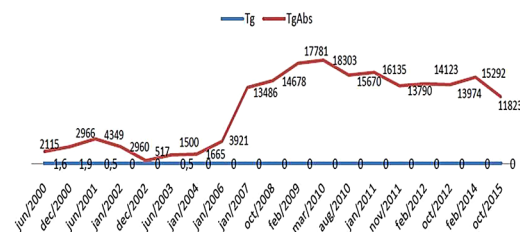

**Figure 1** Thyroglobulin (Tg) and Tg antibody (TgAb) evolution during follow-up.

**Figure 2** Post-treatment scintigraphy (with single photon emission CT) after administration of 135mCi of  $^{131}\text{I}$  (February 2009) showing a strong bilateral pulmonary uptake more pronounced in inferior lobes.

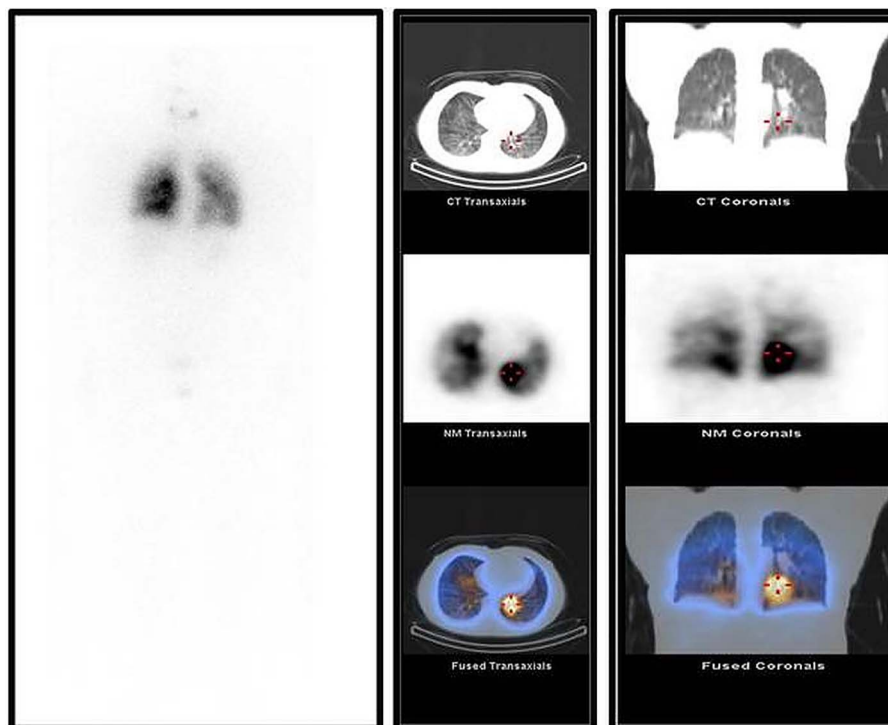

$^{131}\text{I}$ , following levothyroxine withdrawal, which showed strong bilateral pulmonary uptake that was more pronounced in inferior lobes at post-treatment scintigraphy combined with single photon emission CT (SPECT/CT) (figure 2). The patient performed a brain, neck and chest CT (December 2009), which not only confirmed the multiple known pulmonary nodules but also showed a brain lesion, characterised by brain MRI as a lesion of the right frontoparietal lobe, 10 mm in diameter. She was submitted to a surgical excision of pulmonary lesions (January 2010), with histological study confirming them as PTC metastases, and to a fifth RAI treatment with 190mCi of  $^{131}\text{I}$

(April 2010); the post-treatment WBS showed strong pulmonary uptake and also uptake in frontoparietal and cerebellar areas of the brain (figure 3). These lesions were confirmed through brain MRI (figure 4). At that time, the TgAbs reached 18 483 UI/mL. The patient was submitted to gamma knife radiosurgery (GKR) in June 2010, 18 Gy, in frontoparietal and cerebellar lesions. She received oral dexamethasone 2 mg four times a day, beginning the day prior to GKR and lasting for 3 months after treatment. In June 2011, after an initial slight increase of the cerebral lesion documented by MRI, a sixth course of RAI therapy was performed with 238mCi of  $^{131}\text{I}$ ; the WBS showed

**Figure 3** Post-treatment scintigraphy (with single photon emission CT) after administration of 190mCi of  $^{131}\text{I}$  (April 2010) showing strong pulmonary uptake and an uptake in frontoparietal and cerebellar areas of the brain.

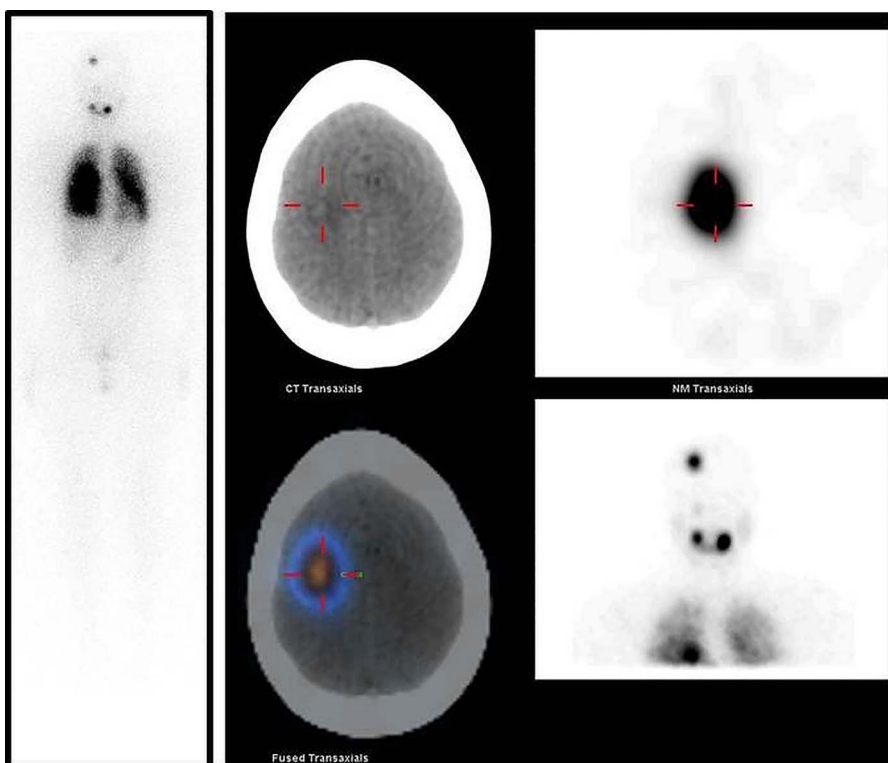

**Figure 4** Brain MRI showing frontoparietal brain lesion before (A) and after (B) gamma knife radiosurgery treatment.

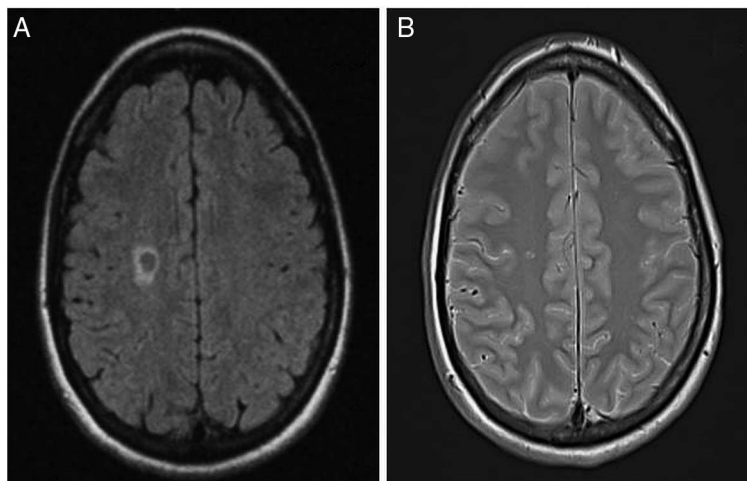

no uptake in cerebral lesion and a less intense uptake in bilateral pulmonary small nodules. In December 2011, the patient was submitted to the last cycle of RAI therapy with 213mCi of  $^{131}\text{I}$ ; the WBS showed remnant pulmonary bilateral small lesions. The last two courses of RAI therapy were performed under recombinant human thyroid-stimulating hormone (TSH) stimulation. At this point, the patient had been submitted to a total cumulative dose of 1255mCi of  $^{131}\text{I}$ . Just before the last round of RAI therapy (December/2011), we performed positron emission tomography (PET/CT) with  $^{124}\text{I}$ , which showed a slight uptake in pulmonary lesions, and an  $^{18}\text{F}$ -fludeoxyglucose PET/CT, which showed no pathological uptake (figure 5). Serial brain MRI performed over time showed reduction of brain metastases (figure 4), punctiform in the latest evaluations, and there was a progressive reduction of TgAbs (figure 1).

#### OUTCOME AND FOLLOW-UP

The patient has now been followed for 15 years, presenting stable cerebral and pulmonary lesions, absence of new structural lesions, progressively decreasing TgAbs levels and no significant alterations in biochemical tests of liver and kidney function or blood count. In addition, she has been clinically free of

intracranial hypertension and demonstrates good performance in her daily activities, more than 60 months after the diagnosis of brain metastases.

#### DISCUSSION

We report a situation of a young woman with an aggressive histological subtype of PTC diagnosed in an advanced stage, with the presence of one mutation conferring a worse prognosis, and the other mutations analysed being negative. BRAF V600E mutation has been associated with lower sodium-iodide symporter (NIS) expression and radioiodine-resistant metastatic lesions; this is in agreement with the evolution of the patient being presented, who was submitted to seven courses of radioiodine therapy with a large cumulative dose to control the disease.<sup>19 20</sup> After initial treatment, her follow-up was particularly interesting as the marker of persistent or recurrent disease was the titre of TgAbs. These antibodies are identified in about 20–25% of patients with differentiated thyroid carcinoma.<sup>21</sup> When present, they interfere with the measurement of Tg, the primary biochemical marker used for thyroid carcinoma surveillance, which precludes Tg use for patient monitoring. There has been growing evidence that TgAbs levels themselves may serve

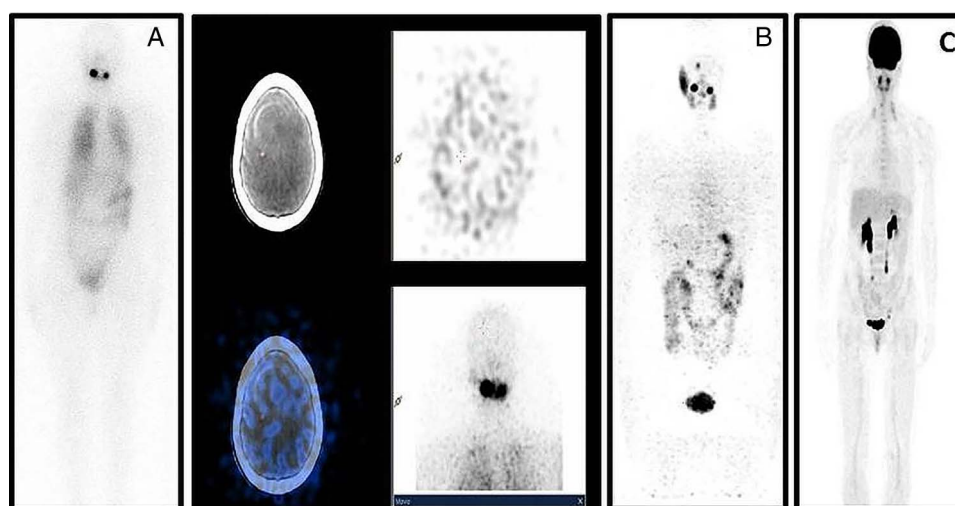

**Figure 5** (A) Post-treatment scintigraphy (with single photon emission CT) after administration of 213mCi of  $^{131}\text{I}$  (December 2011) showing only remaining pulmonary bilateral small lesions; (B) positron emission tomography CT (PET/CT) with  $^{124}\text{I}$  showing a slight uptake in pulmonary lesions (December 2011); (C)  $^{18}\text{F}$ -fludeoxyglucose PET/CT showing no abnormal uptake.

as a surrogate biochemical marker of disease persistence and response to therapy. However, the timing of testing and the duration to the maximal response seems to differ from Tg. For instance, there may be an initial transient rise in TgAbs after RAI therapy.<sup>22</sup> Also, it has been shown that the eventual disappearance of TgAbs takes approximately 2–3 years on average, with some patients having a very slow decrease of TgAbs levels that can take much longer than 3 years to resolve.<sup>22–24</sup> We and others advocate that the best approach for patients with persistently detectable (or even rising) TgAbs is to perform a prompt evaluation;<sup>25</sup> this was carried out in the case we report and led to the diagnosis of distant metastases. The approach should be different for patients with rising TG, in whom the performance of a WBS is indicated. However, we must take into account that neither the probability of finding thyroid cancer in this setting nor the best method for disease localisation has been firmly established. In our patient, the ultrasound evaluations were persistently normal but the exponential rise of TgAbs led to the performance of WBS and CT, which confirmed the presence of secondary lesions.

Compared to other locations, brain metastases from PTC are extremely rare and are often associated with poor prognosis.<sup>7</sup> The majority of brain metastases involve brain parenchyma, as in our case, probably due to the blood–meningeal barrier, and blood distribution within the brain and central nervous system.<sup>26</sup> As shown in previous case reports,<sup>27–28</sup> patients with brain metastases usually showed other secondary localisations such as in the lungs, bones or liver, which may be primary metastatic sites potentially through haematogenic dissemination. Brain metastases can be unique or numerous, clinically silent or very symptomatic, leading to intracranial high pressure and strong headaches, vomiting or focal neurological complications.<sup>29</sup> Fortunately, in our patient, these lesions were always completely silent. According to different authors, the reported median survival of PTC brain metastases varies from 4 to 33 months.<sup>8–18</sup> Predictive factors of survival seem to be advanced age, male gender, extra-thyroidal invasion and metastases at presentation, histological grade and incomplete resection of primary thyroid cancer.<sup>30</sup> In our patient, the early detection of recurrent disease inferred by indirect markers (TgAbs) led to a more aggressive approach, which probably contributed to the unusually good outcome.

Several treatment modalities have been used in a limited number of patients with intracranial metastatic PTC, including surgical resection, external beam radiation, radiosurgery (including GKR) and radioiodine therapy.<sup>16</sup> To date, chemotherapy has not been recommended in patients with brain metastases from PTC.<sup>16</sup> Surgical resection is only possible for accessible lesions, and external beam radiation for cerebral metastases can also cause complications such as cerebral oedema and trans-stentorial herniations.<sup>31</sup> Thus, in our patient, we chose to perform GKR. The use of this technique has not been well defined and only scattered data have been reported.<sup>17–32</sup> This approach has the advantage of being minimally invasive and, in our case, it improved tumour control. Some authors have also suggested that the combination of GKR with RAI therapy, in comparison to each modality alone, would improve tumour management.<sup>33</sup> Once cerebral lesions in our patient showed radioiodine uptake, she was also submitted to two additional RAI treatments. Given the possibility that even small metastatic brain tissue growth can cause significant symptoms, we decided to avoid the prolonged stimulation by TSH that occurs during thyroid hormone withdrawal. Even without a formal indication, we decided to use recombinant human TSH stimulation because we think it is the

most reasonable approach. Although guidelines for clinical practice cannot be derived from isolated reports, the authors think that this case illustrates how different modes of follow-up and treatment can be used to promote asymptomatic and prolonged survival.

In conclusion, we present an atypical case of brain metastasis of PTC in a young woman, whose follow-up was performed using TgAbs levels. Pulmonary and brain metastases were surgically, radiosurgically and radiometabolically treated, resulting in a longer survival rate than those reported in similar cases. Early detection and specific treatment may have been key factors to maintain the patient's quality of life, avoiding the development of complications such as brain hypertension, and to prolong her survival.

### Learning points

- ▶ Thyroglobulin antibody (TgAb) levels can be a surrogate biochemical marker of papillary thyroid carcinoma (PTC) persistence and response to therapy.
- ▶ Persistent or rising levels of TgAbs should lead to a prompt evaluation similar to that in a patient with persistent or rising Tg.
- ▶ The early detection and treatment of selected PTC brain metastases with GKR and RAI can result in a long survival.

**Acknowledgements** The authors thank Dr Gracinda Costa, Director of Nuclear Medicine Department, for all the support given during the follow-up of the patient and for the preparation of the images presented in this article.

**Competing interests** None declared.

**Patient consent** Obtained.

**Provenance and peer review** Not commissioned; externally peer reviewed.

### REFERENCES

- 1 Hundahl SA, Fleming ID, Fremgen AM, *et al.* A National Cancer Data Base report on 53,856 cases of thyroid carcinoma treated in the U.S., 1985–1995. *Cancer* 1998;83:2638–48.
- 2 Mazzaferri EL, Young RL, Oertel JE, *et al.* Papillary thyroid carcinoma: the impact of therapy in 576 patients. *Medicine (Baltimore)* 1977;56:171–96.
- 3 Chow SM, Law SC, Chan JK, *et al.* Papillary microcarcinoma of the thyroid: prognostic significance of lymph node metastasis and multifocality. *Cancer* 2003;98:31–40.
- 4 Qubain SW, Nakano S, Baba M, *et al.* Distribution of lymph node micrometastasis in pN0 well-differentiated thyroid carcinoma. *Surgery* 2002;131:249–56.
- 5 Durante C, Haddy N, Baudin E, *et al.* Long-term outcome of 444 patients with distant metastases from papillary and follicular thyroid carcinoma: benefits and limits of radioiodine therapy. *J Clin Endocrinol Metab* 2006;91:2892–9.
- 6 Lee J, Soh EY. Differentiated thyroid carcinoma presenting with distant metastasis at initial diagnosis: clinical outcomes and prognostic factors. *Ann Surg* 2010;251:114–19.
- 7 Blankenship DR, Chin E, Terris DJ. Contemporary management of thyroid cancer. *Am J Otolaryngol* 2005;26:249–60.
- 8 Biswal BM, Bal CS, Sandhu MS, *et al.* Management of intracranial metastases of differentiated carcinoma of thyroid. *J Neurooncol* 1994;22:77–81.
- 9 Henriques de Figueiredo B, Godbert Y, Soubeyran I, *et al.* Brain metastases from thyroid carcinoma: a retrospective study of 21 patients. *Thyroid* 2014;24:270–6.
- 10 Hijiyanakis P, Jefferies S, Harmer CL. Brain metastases in patients with differentiated thyroid carcinoma. *Clin Oncol* 1996;8:327–30.
- 11 Chiu AC, Delpassand ES, Sherman SI. Prognosis and treatment of brain metastases in thyroid carcinoma. *J Clin Endocrinol Metab* 1997;82:3637–42.
- 12 Samuel AM, Shah DH. Brain metastases in well-differentiated carcinoma of the thyroid. *Tumori* 1997;83:608–10.
- 13 Ikekubo K, Hino M, Ito H, *et al.* [Seven cases of brain metastasis from papillary thyroid carcinoma]. *Kaku Igaku* 2000;37:349–57.
- 14 Misaki T, Iwata M, Kasagi K, *et al.* Brain metastasis from differentiated thyroid cancer in patients treated with radioiodine for bone and lung lesions. *Ann Nucl Med* 2000;14:111–14.



- 15 Salvati M, Frati A, Rocchi G, *et al.* Single brain metastasis from thyroid cancer: report of twelve cases and review of the literature. *J Neurooncol* 2001;51:33–40.
- 16 McWilliams RR, Giannini C, Hay ID, *et al.* Management of brain metastases from thyroid carcinoma: a study of 16 pathologically confirmed cases over 25 years. *Cancer* 2003;98:356–62.
- 17 Kim IY, Kondziolka D, Niranjan A, *et al.* Gamma knife radiosurgery for metastatic brain tumors from thyroid cancer. *J Neurooncol* 2009;93:355–9.
- 18 Bernad DM, Sperduto PW, Souhami L, *et al.* Stereotactic radiosurgery in the management of brain metastases from primary thyroid cancers. *J Neurooncol* 2010;98:249–52.
- 19 Ricarte-Filho JC, Ryder M, Chitale DA, *et al.* Mutational profile of advanced primary and metastatic radioactive iodine-refractory thyroid cancers reveal distinct pathogenic roles for BRAF, PIK3CA, and AKT1. *Cancer Res* 2009;69:4885–93.
- 20 Durante C, Puxeddu E, Ferretti E, *et al.* BRAF mutations in papillary thyroid carcinomas inhibit genes involved in iodine metabolism. *J Clin Endocrinol Metab* 2007;92:2840–3.
- 21 Spencer CA, Takeuchi M, Kazarosyan M, *et al.* Serum thyroglobulin autoantibodies: prevalence, influence on serum thyroglobulin measurement, and prognostic significance in patients with differentiated thyroid carcinoma. *J Clin Endocrinol Metab* 1998;83:1121–7.
- 22 Görges R, Maniecki M, Jentzen W, *et al.* Development and clinical impact of thyroglobulin antibodies in patients with differentiated thyroid carcinoma during the first 3 years after thyroidectomy. *Eur J Endocrinol* 2005;153:49–55.
- 23 Chiovato L, Latrofa F, Braverman LE, *et al.* Disappearance of humoral thyroid autoimmunity after complete removal of thyroid antigens. *Ann Intern Med* 2003;139(Pt 1):346–51.
- 24 Thomas D, Liakos V, Vassiliou E, *et al.* Possible reasons for different pattern disappearance of thyroglobulin and thyroid peroxidase autoantibodies in patients with differentiated thyroid carcinoma following total thyroidectomy and iodine-131 ablation. *J Endocrinol Invest* 2007;30:173–80.
- 25 Ringel MD, Nabhan F. Approach to follow-up of the patient with differentiated thyroid cancer and positive anti-thyroglobulin antibodies. *J Clin Endocrinol Metab* 2013;98:3104–10.
- 26 Al-Dhahri SF, Al-Amro AS, Al-Shakwer W, *et al.* Cerebellar mass as a primary presentation of papillary thyroid carcinoma: case report and literature review. *Head Neck Oncol* 2009;1:23.
- 27 Ota T, Bando Y, Hirai M, *et al.* Papillary carcinoma of the thyroid with distant metastases to the cerebrum: a case report. *Jpn J Clin Oncol* 2001;31:112–15.
- 28 Tsuda K, Tsurushima H, Takano S, *et al.* Brain metastasis from papillary thyroid carcinomas. *Mol Clin Oncol* 2013;1:817–819.
- 29 Parker LN, Wu SY, Kim DD, *et al.* Recurrence of papillary thyroid carcinoma presenting as a focal neurologic deficit. *Arch Intern Med* 1986;146:1985–7.
- 30 Dinneen SF, Valimaki MJ, Bergstralh EJ, *et al.* Distant metastases in papillary thyroid carcinoma: 100 cases observed at one institution during 5 decades. *T J Clin Endocrinol Metab* 1995;80:2041–5.
- 31 Young DF, Posner JB, Chu F, *et al.* Rapid-course radiation therapy of cerebral metastases: results and complications. *Cancer* 1974;34:1069–76.
- 32 Miranda ER, Padrão EL, Silva BC, *et al.* Papillary thyroid carcinoma with brain metastases: an unusual 10-year-survival case. *Thyroid* 2010;20:657–61.
- 33 Cha ST, Jarrahy R, Mathiesen RA, *et al.* Cerebellopontine angle metastasis from papillary carcinoma of the thyroid: case report and literature review. *Surg Neurol* 2000;54:320–6.

Copyright 2016 BMJ Publishing Group. All rights reserved. For permission to reuse any of this content visit <http://group.bmj.com/group/rights-licensing/permissions>.  
BMJ Case Report Fellows may re-use this article for personal use and teaching without any further permission.

Become a Fellow of BMJ Case Reports today and you can:

- Submit as many cases as you like
- Enjoy fast sympathetic peer review and rapid publication of accepted articles
- Access all the published articles
- Re-use any of the published material for personal use and teaching without further permission

For information on Institutional Fellowships contact [consortiasales@bmjgroup.com](mailto:consortiasales@bmjgroup.com)

Visit [casereports.bmj.com](http://casereports.bmj.com) for more articles like this and to become a Fellow